



...going one step further



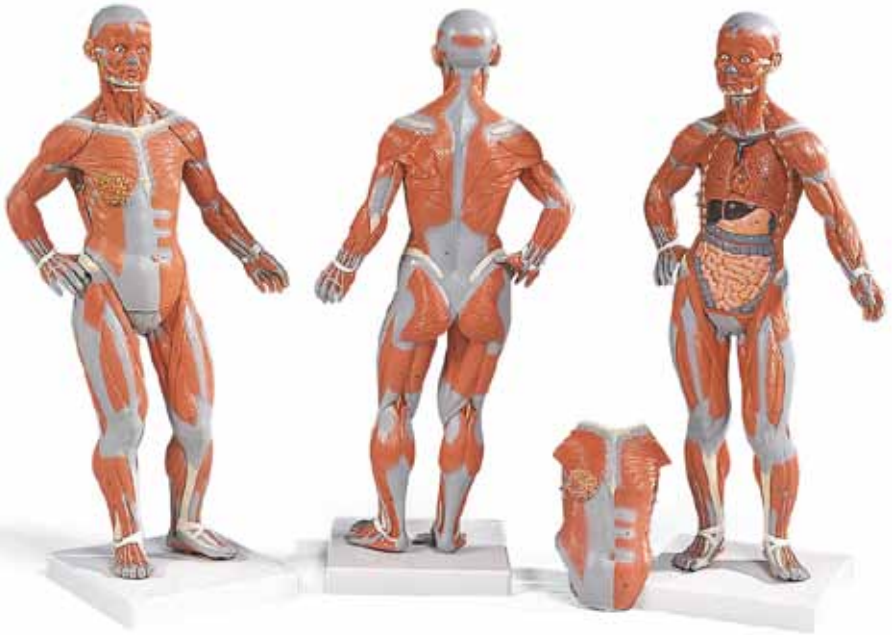

B59

(1000212)

Caput

- 1 Cartilago alaris major nasi
- 2 Mandibula, corpus
- 3 Os hyoideum
- 4 Galea aponeurotica
- 5 M. epicranius, M. occipitofrontalis, venter frontalis
- 6 M. auricularis anterior
- 7 M. auricularis superior
- 8 M. auricularis posterior
- 9 M. epicranius, M. occipitofrontalis, venter occipitalis
- 10 M. orbicularis oculi
- 11 M. zygomaticus minor
- 12 M. nasalis
- 13 M. orbicularis oris
- 14 M. zygomaticus major
- 15 M. buccinator
- 16 M. masseter
- 17 M. risorius
- 18 M. depressor anguli oris
- 19 M. depressor labii inferioris
- 20 M. mentalis
- 21 M. mylohyoideus
- 22 M. digastricus, venter anterior
- 23 Glandula parotidea
- 24 Glandula submandibularis

Collum, Cervix

- 25 M. omohyoideus, venter superior
- 26 M. omohyoideus, venter inferior
- 27 M. sternohyoideus
- 28 M. sternocleidomastoideus
- 29 M. scalenus anterior
- 30 M. scalenus medius
- 31 M. levator scapulae
- 32 M. splenius capitis
- 33 Cartilago thyroidea

Extremitas Superior

- 34 Clavicula
- 35 Scapula, spina
- 36 M. deltoideus
- 37 M. biceps brachii, caput longum
- 38 M. biceps brachii, caput breve
- 39 M. brachialis
- 40 M. triceps brachii, caput laterale
- 41 M. triceps brachii, caput longum
- 42 M. brachioradialis
- 43 M. extensor carpi radialis longus
- 44 M. extensor carpi radialis brevis
- 45 M. pronator teres
- 46 M. flexor carpi radialis

- 47 M. palmaris longus
- 48 M. flexor digitorum superficialis
- 49 M. flexor carpi ulnaris
- 50 M. extensor digitorum
- 51 M. extensor digiti minimi
- 52 M. extensor carpi ulnaris
- 53 M. anconeus
- 54 M. abductor pollicis longus

Extremitas Inferior

- 55 Tibia
- 56 Fibula
- 57 Malleolus medialis
- 58 Malleolus lateralis
- 59 Os metatarsale I
- 60 Tendo calcanei
- 61 M. gluteus maximus
- 62 M. tensor fasciae latae
- 63 Tractus iliotibialis
- 64 M. rectus femoris
- 65 M. vastus lateralis
- 66 M. vastus medialis
- 67 M. sartorius
- 68 M. iliopsoas
- 69 M. pectineus
- 70 M. adductor longus
- 71 M. gracilis
- 72 M. adductor magnus
- 73 M. semimembranosus
- 74 M. semitendinosus
- 75 M. biceps femoris, caput longum
- 76 M. biceps femoris, caput breve
- 77 M. tibialis anterior
- 78 M. extensor digitorum longus
- 79 M. fibularis (peroneus) longus
- 80 M. fibularis (peroneus) brevis
- 81 M. gastrocnemius, caput laterale
- 82 M. gastrocnemius, caput mediale
- 83 M. soleus
- 84 M. flexor digitorum longus
- 85 M. extensor hallucis longus

Truncus**Thorax**

- 86 Sternum
- 87 Sternum, processus xiphoideus
- 88 Sternum, manubrium
- 89 Costa
- 90 M. infraspinatus
- 91 M. teres minor
- 92 M. teres major
- 93 M. latissimus dorsi
- 94 Fascia thoracolumbalis

Latin

- 95 M. trapezius, pars ascendens
- 96 M. trapezius, pars descendens
- 97 M. trapezius, pars transversa
- 98 M. serratus anterior
- 99 Mm. intercostales interni
- 100 M. pectoralis major, pars abdominalis
- 101 M. pectoralis major, pars sternocostalis
- 102 M. pectoralis major, pars clavicularis
- 103 M. transversus thoracis
- 104 Diaphragma
- 105 Cor
- 106 Aorta, pars ascendens
- 107 V. cava superior
- 108 Pulmo
- 109 Mamma, lobuli glandulae

Abdomen

- 110 M. obliquus internus abdominis
- 111 M. obliquus externus abdominis
- 112 Vagina m. recti abdominis, lamina anterior
- 113 Linea alba
- 114 M. rectus abdominis
- 115 Intersectio tendinea
- 116 Vagina m. recti abdominis, lamina posterior
- 117 Linea arcuata
- 118 M. transversus abdominis
- 119 Gaster
- 120 Hepar
- 121 Vesica biliaris
- 122 Splen (Lien)
- 123 Intestinum tenue
- 124 Colon
- 125 Crista iliaca

Muscle Figure

English

Head

- 1 Major alar cartilage
- 2 Mandibular body
- 3 Hyoid bone
- 4 Galea aponeurotica
- 5 Epicranial muscle, Frontal belly of occipitofrontalis muscle
- 6 Auricularis anterior muscle
- 7 Auricularis superior muscle
- 8 Auricularis posterior muscle
- 9 Epicranial muscle, Occipital belly of occipitofrontalis muscle
- 10 Orbicularis oculi muscle
- 11 Zygomaticus minor muscle
- 12 Nasal muscle
- 13 Orbicularis oris muscle
- 14 Zygomaticus major muscle
- 15 Buccinator muscle
- 16 Masseter muscle
- 17 Risorius muscle
- 18 Depressor anguli oris muscle
- 19 Depressor labii inferioris muscle
- 20 Mental muscle
- 21 Mylohyoideus muscle
- 22 Anterior belly of digastric muscle
- 23 Parotid gland
- 24 Submandibular gland

Neck

- 25 Superior belly of omohyoid muscle
- 26 Inferior belly of omohyoid muscle
- 27 Sternohyoideus muscle
- 28 Sternocleidomastoideus muscle
- 29 Scalenus anterior muscle
- 30 Scalenus medius muscle
- 31 Levator scapulae muscle
- 32 Splenius capitis muscle
- 33 Thyroid cartilage

Superior extremity

- 34 Clavicle
- 35 Scapular spine
- 36 Deltoides muscle
- 37 Long head of biceps brachii muscle
- 38 Short (medial) head of biceps brachii muscle
- 39 Brachialis muscle
- 40 Lateral head of triceps brachii muscle
- 41 Long head of triceps brachii muscle
- 42 Brachioradialis muscle
- 43 Extensor carpi radialis longus muscle
- 44 Extensor carpi radialis brevis muscle
- 45 Pronator teres muscle
- 46 Flexor carpi radialis muscle

- 47 Palmaris longus muscle
- 48 Flexor digitorum superficialis muscle
- 49 Flexor carpi ulnaris muscle
- 50 Extensor digitorum muscle of hand
- 51 Extensor digiti minimi muscle
- 52 Extensor carpi ulnaris muscle
- 53 Anconeus muscle
- 54 Abductor pollicis longus muscle

Inferior extremity

- 55 Tibia (shin bone)
- 56 Fibula
- 57 Medial malleolus
- 58 Lateral malleolus
- 59 Metatarsal bone I
- 60 Heel tendon
- 61 Gluteus maximus muscle
- 62 Tensor fasciae latae muscle
- 63 Iliotibial tract
- 64 Rectus femoris muscle
- 65 Vastus lateralis muscle
- 66 Vastus medialis muscle
- 67 Sartorius muscle
- 68 Iliopsoas muscle
- 69 Pectineus muscle
- 70 Adductor longus muscle
- 71 Gracilis muscle
- 72 Adductor magnus muscle
- 73 Semimembranosus muscle
- 74 Semitendinosus muscle
- 75 Long head of biceps femoris muscle
- 76 Short head of biceps femoris muscle
- 77 Tibialis anterior muscle
- 78 Extensor digitorum longus muscle (of foot)
- 79 Peroneus longus muscle
- 80 Peroneus brevis muscle
- 81 Lateral (great) head of gastrocnemius muscle
- 82 Medial head of gastrocnemius muscle
- 83 Soleus muscle
- 84 Flexor digitorum longus muscle
- 85 Extensor hallucis longus muscle

Trunk

Thorax

- 86 Breast bone
- 87 Xiphoid process
- 88 Manubrium of sternum
- 89 Rib
- 90 Infrapinatus muscle
- 91 Teres minor muscle
- 92 Teres major muscle
- 93 Latissimus dorsi muscle
- 94 Thoracolumbar fascia

English

- 95 Trapezius muscle, ascending part
- 96 Trapezius muscle, descending part
- 97 Trapezius muscle, transverse part
- 98 Serratus anterior muscle
- 99 Internal intercostal muscles
- 100 Abdominal part of pectoralis major muscle
- 101 Sternocostal part of pectoralis major muscle
- 102 Clavicular part of pectoralis major muscle
- 103 Transversus thoracis muscle
- 104 Diaphragm
- 105 Heart
- 106 Ascending aorta
- 107 Superior vena cava
- 108 Lung
- 109 Glandular lobules of breast

Abdomen

- 110 Obliquus internus abdominis muscle
- 111 Obliquus externus abdominis muscle
- 112 Anterior sheath of rectus abdominus muscle
- 113 White line of abdomen
- 114 Rectus abdominis muscle
- 115 Tendinous intersection
- 116 Posterior sheath of rectus abdominus muscle
- 117 Arcuate line
- 118 Transversus abdominis muscle
- 119 Stomach
- 120 Liver
- 121 Gallbladder
- 122 Spleen
- 123 Small bowel (small intestine)
- 124 Colon
- 125 Crest of ilium