



...going one step further



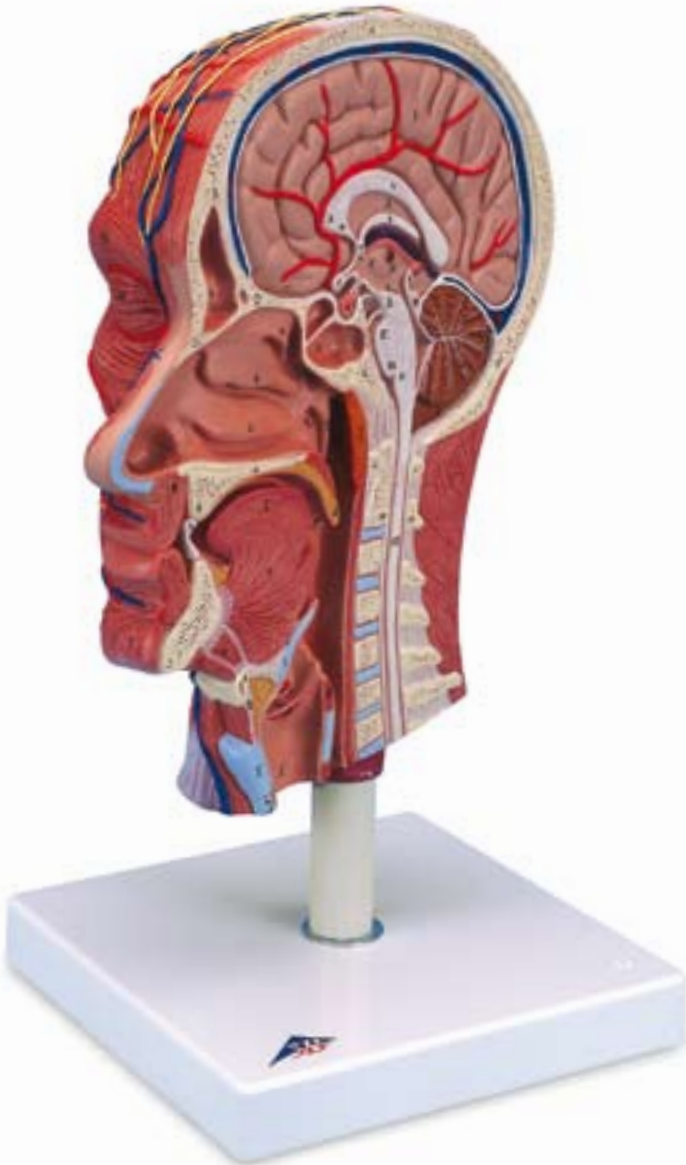

C14

OSSA

- A Os parietale
- B Os frontale
- a Sinus frontalis
- C Os nasale
- D Os ethmoidale
- E Os sphenoidale
- b Sinus sphenoidalis
- F Os occipitale
- G Maxilla
- H Os palatinum
- I Mandibula
- K Os hyoideum
- L Atlas
- M Axis

ENCEPHALON

- I Telencephalon
- II Diencephalon
- III Mesencephalon
- IV Metencephalon
- V Myelencephalon
- I, II, III Cerebrum
- 1 Sinus sagittalis superior
- 2 Tentorium cerebelli
- 3 Cerebellum
- 3a Arbor vitae
- 4 Corpus callosum
- 4a Rostrum corporis callosi
- 4b Genu corporis callosi
- 5 Septum pellucidum
- 6 Fornix
- 7 Commissura anterior
- 8 Adhesio interthalamica
- 9 Commissura posterior
- 10 Thalamus
- 11 Foramen interventriculare
- 12 Aqueductus mesencephali
- 13 Ventriculus quartus
- 14 Glandula pinealis
- 15 Chiasma opticum
- 16 Hypophysis
- 17 Corpus mammillare
- 18 Lamina tecti
- 19 Velum medullare superius
- 20 Pons
- 21 Medulla oblongata
- 22 Medulla spinalis

CAVITAS NASI, CAVITAS PHARYNGIS et CAVITAS ORIS

- a Concha nasalis superior
- b Concha nasalis media

- c Concha nasalis inferior
- d Ostium pharyngeum tubae auditivum
- e Recessus pharyngeus
- f Tonsilla pharyngealis
- g M. orbicularis oris
- h Dentes incisivi
- i Uvula palatina
- k Tonsilla palatina
- l Lingua
- m M. geniohyoideus
- n M. mylohyoideus
- o Pharynx
- p M. genioglossus

23 LARYNX

- I Epiglottis
- II Cartilago thyroidea
- III Cartilago cricoidea
- IV Lig. thyrohyoideum medianum
- V Lig. cricothyroideum medianum
- VI M. arytenoideus transversus
- VII Plica vestibularis
- VIII Plica vocalis
- IX Ventriculus laryngis
- X Trachea
- XI Oesophagus

MUSCULI

- 24 M. occipitofrontalis, venter frontalis
- 24a Galea aponeurotica
- 25 M. occipitofrontalis, venter occipitalis
- 26 M. auricularis posterior
- 27 M. auricularis anterior
- 28 M. temporoparietalis
- 24, 25+28 M. epicranius
- 29 M. orbicularis oculi, pars orbitalis
- 30 M. orbicularis oculi, pars palpebralis
- 31 M. nasalis
- 32 M. levator labii superioris alaeque nasi
- 33 M. levator labii superioris
- 34 M. zygomaticus minor
- 35 M. orbicularis oris
- 36 M. zygomaticus major
- 37 M. buccinator
- 38 M. risorius
- 39 M. depressor anguli oris
- 40 M. depressor labii inferioris
- 41 M. mentalis
- 42 M. masseter
- 43 M. sternocleidomastoideus
- 44 M. digastricus
- 45 M. stylohyoideus
- 46 M. mylohyoideus

Latin

- 47 M. sternohyoideus
- 48 M. thyrohyoideus
- 49 M. omohyoideus, venter superior
- 50 M. trapezius
- 51 M. splenius capitis
- 52 M. levator scapulae
- 53 M. scalenus medius
- 54 M. scalenus anterior
- 55 M. semispinalis capitis

VASA SANGUINEA

ARTERIAE

- 56 A. carotis communis
- 57 A. facialis
- 58 A. transversa faciei
- 59 A. temporalis superficialis
- 59a Ramus parietalis
- 59b Ramus frontalis
- 60 A. auricularis posterior
- 61 A. occipitalis

VENAE

- 62 V. jugularis anterior
- 63 V. jugularis externa
- 64 V. jugularis interna
- 65 V. facialis
- 66 V. occipitalis

NERVI

- a N. facialis
- b N. auriculotemporalis
- c N. zygomaticus
- d N. buccalis
- e Ramus marginalis mandibulae nervi facialis
- f N. auricularis posterior
- g N. auricularis magnus
- h N. occipitalis minor
- i N. occipitalis major
- k N. transversus colli
- l N. supraclavicularis
- m N. accessorius

- 67 Auris externa
- 68 Glandula parotidea



Half Head with Musculature

English

Median section

BONES

- A Parietal bone
- B Frontal bone
- a Frontal sinus
- C Nasal bone
- D Ethmoidal bone
- E Sphenoid
- b Sphenoidal sinus
- F Occipital bone
- G Maxilla
- H Palatine bone
- I Mandible
- K Hyoid bone
- L Atlas
- M Axis

BRAIN

- I Telencephalon
- II Diencephalon
- III Mesencephalon
- IV Metencephalon
- V Myelencephalon
- I, II, III Cerebrum
- 1 Superior sagittal sinus
- 2 Tentorium cerebelli
- 3 Cerebellum
- 3a Arbor vitae
- 4 Corpus callosum
- 4a Rostrum of corpus callosum
- 4b Genu of corpus callosum
- 5 Pellucid septum
- 6 Fornix
- 7 Anterior commissure
- 8 Interthalamic adhesion
- 9 Posterior commissure
- 10 Thalamus
- 11 Interventricular foramen
- 12 Aqueduct of midbrain
- 13 Fourth ventricle
- 14 Pineal gland
- 15 Optic chiasm
- 16 Pituitary gland
- 17 Mammillary body
- 18 Tectal plate
- 19 Superior medullary velum
- 20 Pons
- 21 Medulla oblongata
- 22 Spinal cord

NASAL CAVITY, CAVITY of PHARYNX and ORAL CAVITY

- a Superior nasal concha

- b Middle nasal concha
- c Inferior nasal concha
- d Pharyngeal opening of auditory tube
- e Pharyngeal recess
- f Pharyngeal tonsil
- g Orbicularis oris
- h Incisors
- i Palatine uvula
- k Palatine tonsil
- l Tongue
- m Genohyoid
- n Mylohyoid
- o Pharynx
- p Genioglossus

23 LARYNX

- I Epiglottis
- II Thyroid cartilage
- III Cricoid cartilage
- IV Median thyrohyoid ligament
- V Median cricothyroid ligament
- VI Transverse arytenoid
- VII Vestibular fold
- VIII Vocal fold
- IX Laryngeal ventricle
- X Trachea
- XI Esophagus

Muscle side

MUSCLES

- 24 Frontal belly of occipitofrontalis
- 24a Epicranial aponeurosis
- 25 Occipital belly of occipitofrontalis
- 26 Auricularis posterior
- 27 Auricularis anterior
- 28 Temporoparietalis
- 24, 25 + 28 Epicranius
- 29 Orbital part of orbicularis oculi
- 30 Palpebral part of orbicularis oculi
- 31 Nasalis
- 32 Levator labii superioris alaeque nasi
- 33 Levator labii superioris
- 34 Zygomaticus minor
- 35 Orbicularis oris
- 36 Zygomaticus major
- 37 Buccinator
- 38 Risorius
- 39 Depressor anguli oris
- 40 Depressor labii inferioris
- 41 Mentalis
- 42 Masseter
- 43 Sternocleidomastoid
- 44 Digastric

English

- 45 Stylohyoid
- 46 Mylohyoid
- 47 Sternohyoid
- 48 Thyrohyoid
- 49 Superior belly of omohyoid
- 50 Trapezius
- 51 Splenius capitis
- 52 Levator scapulae
- 53 Scalenus medius
- 54 Scalenus anterior
- 55 Semispinalis capitis

BLOOD VESSELS

ARTERIES

- 56 Common carotid artery
- 57 Facial artery
- 58 Transverse facial artery
- 59 Superficial temporal artery
- 59a Parietal branch
- 59b Frontal branch
- 60 Posterior auricular artery
- 61 Occipital artery

VEINS

- 62 Anterior jugular vein
- 63 External jugular vein
- 64 Internal jugular vein
- 65 Facial vein
- 66 Occipital vein

NERVES

- a Facial nerve
 - b Auriculotemporal nerve
 - c Zygomatic nerve
 - d Buccal nerve
 - e Marginal mandibular branch of facial nerve
 - f Posterior auricular nerve
 - g Great auricular nerve
 - h Lesser occipital nerve
 - i Greater occipital nerve
 - k Transverse cervical nerve
 - l Supraclavicular nerve
 - m Accessory nerve
-
- 67 External ear
 - 68 Parotid gland

